DOI: 10.19102/icrm.2023.14063



TRACING OF THE MONTH

## LEADLESS PACING

## CASE REPORT

# Paradoxical Para-Hisian Pacing Response

TOLGA HAN EFE, MD,<sup>1</sup> IDRIZ MEROVCI, MD,<sup>2</sup> MUHAMMED YUNUS CALAPKULU, MD,<sup>3</sup> CEREN OZDEMIR AL, MD,<sup>3</sup> MERYEM KARA, MD,<sup>3</sup> DUYGU KOCYIGIT BURUNKAYA, MD,<sup>3</sup> ELIF HANDE OZCAN CETIN, MD,<sup>3</sup> AHMET KORKMAZ, MD,<sup>3</sup> OZCAN OZEKE, MD,<sup>3</sup> SERKAN CAY, MD,<sup>3</sup> FIRAT OZCAN, MD,<sup>3</sup> DURSUN ARAS, MD,<sup>4</sup> and SERKAN TOPALOGLU, MD<sup>3</sup>

**ABSTRACT.** Para-Hisian pacing (PHP) is among the most useful maneuvers in cardiac electrophysiology during sinus rhythm and identifies whether retrograde conduction is dependent on the atrioventricular (AV) node. In this maneuver, the retrograde activation time and pattern are compared during capture and loss of capture of the His bundle while pacing from a para-Hisian position. A common misconception about PHP is that it is useful only for septal accessory pathways (APs). However, even with left or right lateral pathways, as long as pacing from the para-Hisian region conducts to the atrium with the activation sequence being analyzed, it can be used to determine whether that activation is AV node-dependent or AP-dependent.

**KEYWORDS.** Atrioventricular re-entrant tachycardia, elecrophysiological maneuvers, para-Hisian pacing.

ISSN 2156-3977 (print) ISSN 2156-3993 (online) CC BY 4.0 license

© 2023 Innovations in Cardiac Rhythm Management

## Case presentation

A 29-year-old woman underwent an electrophysiology study (EPS) because of episodes of palpitations with documented narrow complex tachycardia (NCT). The electrocardiography during sinus rhythm (SR) did not exhibit any delta waves. During the EPS, the patient was in SR with normal atrio–His and His–ventricular intervals of 55 and 45 ms, respectively. Para-Hisian pacing (PHP) was performed to discriminate between a retrograde accessory pathway (AP) and atrioventricular (AV) nodal conduction (Figure 1). Below, we consider what diagnostic information could be retrieved from this tracing.

The authors report no conflicts of interest for the published content. No funding information was provided.

Manuscript received August 20, 2022. Final version accepted January 19, 2023.

Address correspondence to: Ozcan Ozeke, MD, Sağlık Bilimleri Üniversitesi, Ankara Şehir Hastanesi, Kardiyoloji Klinigi, Bilkent, Ankara, 06800, Turkey. Email: ozcanozeke@gmail.com.

### Discussion

PHP is one of the useful maneuvers in cardiac electrophysiology when performed and interpreted correctly. 1–8 It is generally performed in the context of NCT with a central retrograde atrial activation (RAA) sequence where there is a question of AV node re-entry versus AV re-entry utilizing a septal AP. Therefore, it identifies essentially whether retrograde conduction is dependent on the AV node. 9,10 It is an extremely useful maneuver, but careful attention must be paid to both the timing and activation sequence of the RAA. The RAA time and sequence are compared during capture and loss of capture of the His bundle while pacing from a para-Hisian position. 1-8 When the stimulus-atrial (S-A) interval and RAA sequence are unchanged, this indicates retrograde conduction over an AP. When the S–A interval increases due to an identical increase of the stimulus–His interval with the same RAA sequence, this indicates retrograde conduction via an AV nodal pathway. In the current tracing, the S-A interval at the His catheter with wider QRS (second beat in **Figure 1**) was paradoxically shorter compared to that with narrow QRS (third beat in **Figure 1**).

<sup>&</sup>lt;sup>1</sup>Department of Cardiology, University of Health Sciences, Dışkapı Yıldırım Beyazıt Training and Research Hospital, Ankara, Turkey

<sup>&</sup>lt;sup>2</sup>Department of Cardiology, University Clinical Center of Kosovo, Prishtina, Kosovo

<sup>&</sup>lt;sup>3</sup>Department of Cardiology, University of Health Sciences, Ankara City Hospital, Ankara, Turkey

<sup>&</sup>lt;sup>4</sup>Department of Cardiology, İstanbul Medipol University, Istanbul, Turkey

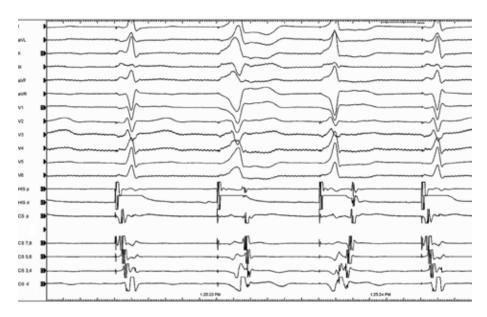

**Figure 1:** Three different QRS morphologies and ventriculoatrial intervals during para-Hisian pacing maneuver. *Abbreviations:* Cs d, coronary sinus distal; Cs p, coronary sinus proximal; His d, His distal; His p, His proximal.

It is important to understand certain limitations before concluding based on PHP.<sup>5,8,11-24</sup> A common misconception about PHP is that it is useful only for septal APs. 25 However, even with left or right lateral APs, as long as pacing from the para-Hisian region conducts to the atrium with the RAA sequence being analyzed, this maneuver can be used to determine whether that activation is AV node-dependent or AP-dependent. In the current tracing, the RAA sequence was converted from a concentric to an eccentric RAA sequence supporting the presence of the left lateral AP. How can the paradoxical situation be explained in this case? While the low-voltage pacing from the right ventricular para-Hisian myocardium was far away from the left lateral AP, the pacing from the same site with high voltage makes it closer to the left lateral AP. Therefore, at very high-output pacing, direct capture of the contralateral bundle (left bundle or left ventricular myocardium) can create earlier activation via a left-sided pathway, with high-output pacing giving a mistaken impression of retrograde AV node activation. 17,18,24 After this extranodal response to the PHP maneuver, an orthodromic AV re-entrant tachycardia using the left posterolateral AP was diagnosed, and the posterolateral AP was ablated with satisfactory results.

#### References

- 1. Hirao K, Otomo K, Wang X, et al. Para-Hisian pacing. A new method for differentiating retrograde conduction over an accessory AV pathway from conduction over the AV node. *Circulation*. 1996;94(5):1027–1035.
- 2. Heidbuchel H, Ector H, Adams J, Van de Werf F. Use of only a regular diagnostic His-bundle catheter for both fast and reproducible "para-Hisian pacing" and stable right ventricular pacing. *J Cardiovasc Electrophysiol.* 1997;8(10): 1121–1132.

- 3. Nakagawa H, Jackman WM. Para-Hisian pacing: useful clinical technique to differentiate retrograde conduction between accessory atrioventricular pathways and atrioventricular nodal pathways. *Heart Rhythm.* 2005;2(6):667–672.
- Iijima T, Kaneko Y, Nakajima T, et al. Measurement of the ventriculoatrial interval from the coronary sinus during para-Hisian pacing may fail to distinguish ventriculoatrial nodal conduction from conduction over a septal accessory pathway. J Arrhythm. 2015;31(1):33–37.
- 5. Sheldon SH, Li HK, Asirvatham SJ, McLeod CJ. Parahisian pacing: technique, utility, and pitfalls. *J Interv Card Electrophysiol.* 2014;40(2):105–116.
- 6. Das MK. Para-Hisian versus pure-Hisian pacing. *Heart Rhythm.* 2006;3(12):1419–1420.
- Ali H, Foresti S, Lupo P, et al. Para-Hisian pacing: new insights of an old pacing maneuver. *JACC Clin Electrophysiol*. 2019;5(11):1233–1252.
- 8. Obeyesekere MN, Leong-Sit P, Gula LJ, Klein GJ. Seven manifestations of para-hisian pacing. *J Cardiovasc Electrophysiol*. 2012;23(9):1035–1036.
- Korkmaz A, Cimen T, Kara M, et al. A dual nodal response to the parahisian pacing and induction of the retrograde right bundle branch block maneuvers. *J Arrhythm*. 2021;37(1):266–268.
- 10. Kara M, Korkmaz A, Karimli E, et al. An unexpected ventriculoatrial block during the parahisian pacing maneuver and the retrograde gap phenomenon. *J Cardiovasc Electrophysiol*. 2020;31(2):550–551.
- Adachi M, Igawa O, Miake J, et al. QRS complex widening due to loss of left bundle branch capture: pitfall of para-Hisian pacing. J Interv Card Electrophysiol. 2009;25(3):213–216.
- van Opstal JM, Crijns HJ. Paradoxical increase of stimulus to atrium interval despite His-bundle capture during para-Hisian pacing. *Europace*. 2009;11(12):1702–1704.
- 13. Sauer WH, Lowery CM. A potential para-Hisian pacing pitfall. *J Cardiovasc Electrophysiol*. 2009;20(4):448.
- Subramanian A, Chauhan VS. Paradoxical extranodal response during para-Hisian pacing: what is the mechanism? *Pacing Clin Electrophysiol*. 2009;32(12):1582–1583.

- 15. Selvaraj RJ, Yerram S, Ramasamy C, Balachander J. An unusual response to para-Hisian pacing: what is the explanation? *Heart Rhythm*. 2013;10(10):1586–1588.
- Ho KL, Nair K, Chauhan VS. Paradoxical response during para-Hisian pacing. What is the mechanism? *Heart Rhythm*. 2012;9(10):1732–1733.
- 17. Yue AM, Foster WM. Para-Hisian pacing: is an accessory pathway present? *Heart Rhythm.* 2012;9(4):624–625.
- 18. Jastrzebski M, Kukla P, Czarnecka D. His bundle capture proximal to the site of bundle branch block: a novel pitfall of the para-Hisian pacing maneuver. *HeartRhythm Case Rep.* 2018;4(1):22–25.
- 19. Kenia AS, Ho RT, Pavri BB. An uncommon response to parahis pacing. *J Cardiovasc Electrophysiol*. 2014;25(7):796–798.
- 20. Mohanan Nair KK, Thajudeen A, Namboodiri N, Valaparambil A. Response to letter to editor titled "Para-Hisian Pacing Maneuver: A Pitfall in the Pitfall". J Cardiovasc Electrophysiol. 2017;28(11):E2.

- 21. Ali H, Cappato R. Para-Hisian pacing maneuver: a pitfall in the pitfall. *J Cardiovasc Electrophysiol*. 2017;28(11):E1.
- Mohanan Nair KK, Thajudeen A, Namboodiri N, Chaithanya K, Abhilash SP, Valaparambil A. Paradoxical increase in stimulus to atrium interval during para-Hisian pacing. *J Cardiovasc Electrophysiol*. 2017;28(5): 571–572.
- 23. Nair KKM, Namboodiri N, Banavalikar B, Abhilash SP, Thajudeen A, Valaparambil A. Observations during paraHisian entrainment. *J Cardiovasc Electrophysiol.* 2017;28(4):451–452.
- 24. Sorgente A, Ali H, Pittalis MC, Cappato R. Left bundle branch block tachycardia in a case of dextrocardia: what is the mechanism? *J Cardiovasc Electrophysiol.* 2013;24(12):1432–1434.
- Asirvatham SJ, Cha YM. Parahisian pacing. In: Asirvatham SJ, Cha YM, Friedman P, eds. Mayo Clinic Electrophysiology Manual. Rochester, MN: Mayo Clinic Scientific Press; 2014: 90.