

DOI: 10.5336/caserep.2021-85132

Emphysematous Pyelonephritis with Left Renal Vein Thrombosis-Case Report Successfully Treated by Conservative Methods

Esra DEMİR^a, ¹⁰ Vedat Buğra EROL^a, ¹⁰ Zeliha ARSLAN TAŞKIN^a, ¹⁰ Mustafa Yücel BOZ^b, ¹⁰ Ali MERT^c

^aClinic of Internal Medicine, Medipol Mega University Hospital, İstanbul, Türkiye ^bClinic of Urology, Medipol Mega University Hospital, İstanbul, Türkiye ^cClinic of Infectious Disease. Medipol Mega University Hospital, İstanbul, Türkiye

ABSTRACT Presently emphysematous pyelonephritis is a rare but life-threatening disease, mostly seen in patients with urinary tract obstruction and diabetes mellitus. It is characterized by the production of gas and necrosis in the renal parenchyma, collecting systems, and perinephritic tissue. Radiologically, the Huang and Tseng classification is used to categorize the severity of the disease. Our case was 49 years old female presenting with unconsciousness, fever and bilateral Grade 3 lower extremity eodema one week after left percutaneous nephrolithotomy procedure because of urinary tract stone. Abdominal computerized tomography scan showed renal parenchymal and perinephritic tissue necrosis with the production of gas and renal vein thrombosis which was in accordance with Huang and Tseng classification Grade 3A. We treated our patient with the appropriate antibiotic, enoxaparin sodium, strict glycemic control, and supportive treatment without any surgical intervention or nephrectomy.

Keywords: Emphysematous pyelonephritis; diabetes complications; conservative treatment

Emphysematous pyelonephritis (EP) is an acute and severe necrotizing urinary tract infection (UTI) mostly seen in poorly-controlled diabetic patients and urinary tract obstruction. EP is a sudden onset infection that causes renal parenchymal necrosis, perinephric tissue damage, and gas production. This uncommon and life-threatening condition was firstly described by Kelly and McCullum in 1898. We hereby present a case of EP after manipulation of the urinary tract, currently a rare but one of the most serious complications of diabetes mellitus (DM).

CASE REPORT

A forty-nine years old woman was admitted to the hospital with unconsciousness, fever, and left-sided flank pain. Regarding her medical history, she was diagnosed 18 years before with Type 2 DM. At in-

Received: 03 Jan 2022

terrogatory, the family reported that patients did not use the advised medication and was not regularly controlled despite developing nonproliferative retinopathy over the years. One week before an uneventful left percutaneous nephrolithotomy (PCNL) was performed because of a urinary tract stone. Two days after the procedure she became febrile and unconscious and was diagnosed with a UTI. The patient was hospitalized and treated with Cefuroxime Axetil 250 mg (Bilim Pharmaceuticals Industry and Commerce Inc., Turkey) was administered "per os" twice a day for 5 days in another center. Because of the lack of improvement, the patient was referred to our center. At admission, her temperature was 38 °C, blood pressure 90/50 mmHg, pulse 110/bpm, body mass index (BMI)=25.3kg/m². The patient was pale and confused. Lung examination revealed crepitance on both basilary and middle zones; the cardiovascular

Correspondence: Esra DEMİR

Clinic of Internal Medicine, Medipol Mega University Hospital, İstanbul, Türkiye E-mail: esracokicli@hotmail.com

Peer review under responsibility of Turkiye Klinikleri Journal of Case Reports.

2147-9291 / Copyright © 2022 by Türkiye Klinikleri. This is an open access article under the CC BY-NC-ND license (http://creativecommons.org/licenses/by-nc-nd/4.0/).



examination was normal, pretibial Grade 3 bilateral edema was present, and left costovertebral angle tenderness was positive. Signed informed consent has been taken from the patient.

Laboratory results showed: Hemoglobin 10.5 (12-17) g/dL, mean corpuscular volume 84.4 (80-97) fl, platelet 232 x10³ (130-400) uL, white blood cell 11x10³ (4.5-11) uL, glucose 214 (<100) mg/dL, urea 48 (14-23) mg/dL, creatinine 1.2 (0.7-1.3) mg/dL, sodium 119 (136-145) mmol/L, potassium 4.6 (3.5-5.2) mmol/L, C-reactive protein 232 (<5) mg/L, and albumin 1.7 (3.5-5.2) g/dL. In the urine analysis, 3+ glucose (negative), 15 erythrocytes (<4)/hpf, 158 leukocytes (5) /hpf. Urine culture showed with 105 cfu/mL of extended-spectrum beta-lactamases (ESBLs) producing *Escherichia coli* while blood cultures were negative.

Abdominal computerized tomography (CT) scan showed left renal vein thrombosis and an increase in the size of the left kidney. Cortex and medulla border could not be differentiated, the parenchyma presented a rupture at the upper pole cortex and next to it, in the perirenal and adrenal area, images of air were seen compatible with EP. There were also focal areas of necrosis in the left kidney and several collections of contrast lack urinomas and abscesses were seen be-

tween subcapsular and perirenal areas extending/infiltrating the left psoas muscle (Figure 1, Figure 2, Figure 3).

The patient was diagnosed with EP and intravenous (IV) treatment was started with 1 g/day of ertapenem for 14 days. Enoxaparin sodium 4000 anti-Xa IU twice a day was also given for the treatment of renal vein thrombosis. In early consultation with the department of urology, percutaneous drainage was postponed at the initiation of the antibiotic treatment but close monitoring of infectious parameters and general status was advised to timely drainage of the collecting systems and the kidney or abscesses if necessary.

During the follow-up period; the patient responded well to the antibiotic treatment and no renal or collecting system drainage was necessary. After 14 days of treatment without any significant side effects, glycemic control was achieved and the antibiotic was switched to oral ciprofloxacin (500 mg PO q12h/day for 14 days). Because ciprofloxacin was sensitive as a result of urine culture antibiotic susceptibility test. Thereafter, the patient was discharged with recommendations and prescriptions.

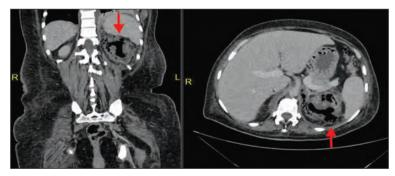

FIGURE 1: Contrast abdominal computerized tomography-scan in axial and coronal plane. Red arrows demonstrating of necrotic, inflamed, gas-filled renal parenchyma.

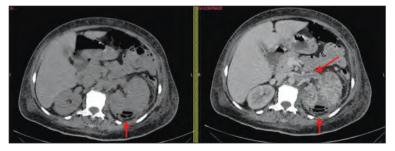

FIGURE 2: Noncontrast/contrast abdominal computerized tomography-scan in transverse plane. Red arrows demonstrating renal vein thrombosis and necrotic, inflamed, gas-filled renal parenchyma.

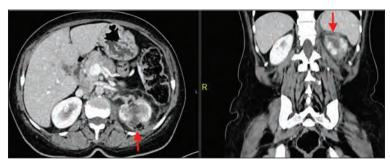

FIGURE 3: Noncontrast/contrast abdominal computerized tomography-scan in axial and coronal plane. Red arrows demonstrating upper pole ruptere of necrotic, inflamed, gas-filled renal parenchyma.

DISCUSSION

PCNL is an effective and safe treatment option for complex or large volume nephrolithiasis.^{4,5} However, PCNL carries some considerable risks, like UTI and post-PCNL sepsis.^{6,7} Systemic inflammatory response syndrome can cause fever because of the released inflammatory mediators during surgical manipulation.8,9 Several studies showed that post-PCNL urosepsis occurs in 0.3%-9.3% of patients, it is a potentially life-threatening and common cause of death.7,8 Female sex, DM, BMI, and pelvicalyceal system dilatation have to increase the risk of urosepsis. Pelvic urine culture is better than bladder urine culture for predicting the potential of post-PCNL sepsis. The most important is the management of complications of PCNL is the use of prophylactic antibiotics for the prevention of sepsis.

Currently, EP is one of the rare urological emergencies that even with high morbidity and mortality rates. The most frequently isolated agents are Enterobacteriaceae such as *E. coli* and *Klebsiella pneumonia*. If low prevalence region of ESBL producing gram-negative bacteria, ceftriaxone or ciprofloxacin or levofloxacin are preferred as empiric therapy, with the switch to the appropriate antibiotic according to culture and antibiogram results. The condition is mainly driven by patient risk factors especially poor glycemic control in DM individuals.

On the other hand, IV ertapenem was started as empirical treatment in our patient. If carbapenem is to be preferred in sepsis patients, there are conflicting studies about the efficacy of ertapenem. However, as in our case, some studies are showing the efficacy

of ertapenem.^{13,14} In addition, in our case, oral ciprofloxacin was used for maintenance after ertapenem treatment was completed. Although there are publications reporting treatment failures in ESBL-positive *E. coli* infections despite in vitro susceptibility, our patient was also successful in ciprofloxacin oral treatment.¹⁵

In our case, we hereby presented a typical EP after the PCNL procedure in an uncontrolled diabetic patient. The patient was administered with unconsciousness, fever, left flank pain, generalized edema. The renal image showed that ipsilateral renal vein thrombosis was evaluated secondary to local renal inflammation. Anticoagulation is planned and the proper antibiotic is chosen for the patient. Before our hospital administration, the patient was given antibiotics that were not covered patient's urine culture antibiogram result. In our clinic, we modify antibiotic therapy based on the identification of the specific pathogen and follow up with the patient without any surgical interventions. After 1 week of the treatment clinical and laboratory, improvements were achieved without any percutaneous intervention or nephrectomy.

Three months of anticoagulation treatment were completed and a control abdominal CT scan with contrast showed a lack of thrombosis in the left renal vein and during follow up period patient's creatinine level was within the normal limit (creatinine: 0.8 mg/dL).

In conclusion, DM affects the host immune system and predisposition to infections. Especially in recent times, EP is a rare but one of the most serious complications of DM. It's a necrotizing, severe infection of the kidney, and mortality rates are very high. The infection is most commonly caused by *E. coli* and when diagnosed appropriate antibiotics

should immediately begin. EP can be diagnosed by abdominal CT-scan and radiologically Huang-Tseng CT-based classification is used to categorize the patients. Conservative management can be considered as the treatment of choice in possible cases and overall long-term outcome isn't worse than surgical interventions.

Acknowledgement

We would like to thank Dr. Cem İdrisoğlu for his contributions.

Source of Finance

During this study, no financial or spiritual support was received neither from any pharmaceutical company that has a direct connection with the research subject, nor from a company that provides or produces medical instruments and materials which may negatively affect the evaluation process of this study.

Conflict of Interest

No conflicts of interest between the authors and / or family members of the scientific and medical committee members or members of the potential conflicts of interest, counseling, expertise, working conditions, share holding and similar situations in any firm.

Authorship Contributions

Idea/Concept: Esra Demir; Design: Vedat Buğra Erol; Control/Supervision: Ali Mert; Data Collection and/or Processing: Cem İdrisoğlu; Analysis and/or Interpretation: Mustafa Yücel Boz; Literature Review: Zeliha Arslan Taşkın; Writing the Article: Esra Demir; Critical Review: Ali Mert; References and Fundings: Vedat Buğra Erol; Materials: Cem İdrisoğlu.

REFERENCES

- Global, regional, and national age-sex specific all-cause and cause-specific mor- tality for 240 causes of death, 1990-2013: a systematic analysis for the Global Burden of Disease Study 2013. Lancet. 2015;385:117-71. [Crossref]
- Michaeli J, Mogle P, Perlberg S, Heiman S, Caine M. Emphysematous pyelonephritis. J Urol. 1984;131(2):203-8. [Crossref] [PubMed]
- Kelly HA, MacCallum WG. Pneumaturia. J.A.M.A.,1898;31:375-81. [Crossref]
- Alyami FA, Skinner TA, Norman RW. Impact of body mass index on clinical outcomes associated with percutaneous nephrolithotomy. Can Urol Assoc J. 2013;7(3-4):E197-201. [Crossref] [PubMed] [PMC]
- Gutierrez J, Smith A, Geavlete P, Shah H, Kural AR, de Sio M, et al; CROES PCNL Study Group. Urinary tract infections and post-operative fever in percutaneous nephrolithotomy. World J Urol. 2013;31(5):1135-40. [Crossref] [PubMed] [PMC]
- Shin TS, Cho HJ, Hong SH, Lee JY, Kim SW, Hwang TK. Complications of percutaneous nephrolithotomy classified by the modified clavien grading system: a single center's experience over 16 years. Korean J Urol. 2011;52(11):769-75. [Crossref] [PubMed] [PMC]
- Gonzalez-Ramirez A, Camarena L, Gutierrez-Aceves J. 1544 risk factors for fever and sepsis after percutaneous nephrolithotomy. The Journal of Urology. 2013;189(4):633. [Crossref]
- Kreydin EI, Eisner BH. Risk factors for sepsis after percutaneous renal stone surgery. Nat Rev Urol. 2013;10(10):598-605. [Crossref] [PubMed]
- 9. Lojanapiwat B, Kitirattrakarn P. Role of preoperative and intraoperative

- factors in mediating infection complication following percutaneous nephrolithotomy. Urol Int. 2011;86(4):448-52. [Crossref] [PubMed]
- Thomas AA, Lane BR, Thomas AZ, Remer EM, Campbell SC, Shoskes DA. Emphysematous cystitis: a review of 135 cases. BJU Int. 2007;100(1):17-20. [Crossref] [PubMed]
- Kosar I, Dinc G, Eren E, Aykemat Y, Kilic M, Kilic H, et al. Investigation of double-carbapenem efficiency in experimental sepsis of colistin-resistant Klebsiella pneumoniae. North Clin Istanb. 2021;8(2):113-8. [PubMed] [PMC]
- Chastain DB, White BP, Cretella DA, Bland CM. Is it time to rethink the notion of carbapenem-sparing therapy against extended-spectrum β-lactamase-producing enterobacteriaceae bloodstream infections? A critical review. Ann Pharmacother. 2018;52(5):484-92. [Crossref] [PubMed]
- Rattanaumpawan P, Werarak P, Jitmuang A, Kiratisin P, Thamlikitkul V. Efficacy and safety of de-escalation therapy to ertapenem for treatment of infections caused by extended-spectrum-β-lactamase-producing Enterobacteriaceae: an open-label randomized controlled trial. BMC Infect Dis. 2017;17(1):183. [Crossref] [PubMed] [PMC]
- Ergün U, Ürk A, Erdem F, Bülbül E, Yekdeş AC. Emphysematous pyelonephritis treated with only parenteral antimicrobial therapy. KSU Medical Journal. 2020;15(1):47-51. [Crossref]
- Seok H, Cha MK, Kang CI, Cho SY, Kim SH, Ha YE, et al. Failure of ciprofloxacin therapy in the treatment of community-acquired acute pyelonephritis caused by in-vitro susceptible Escherichia coli strain producing CTX-type extended-spectrum β-lactamase. Infect Chemother. 2018;50(4):357-61. [Crossref] [PubMed] [PMC]